

Endoscopy

## CASE REPORT

# Cold En Bloc Resection of Large Residual Tissue Using the CoinTip<sup>™</sup> snare

#### Parth J. Parekh, M.D.

Therapeutic Intervention in Gastroenterology | Digestive & Liver Disease Specialists and Sentara Norfolk General

#### **Procedure:**

En bloc removal of residual tissue by cold snare polypectomy.

#### Indications:

A patient was returning for a surveillance colonoscopy after a previous endoscopic mucosal resection (EMR) where a large polyp was found.

#### **Treatment:**

Upon colonoscopy, a 16mm polyp was found at the previous EMR site. The CoinTip snare was able to grasp the polyp in its entirety and provided an en bloc resection. There was no need for injection or diathermic energy.

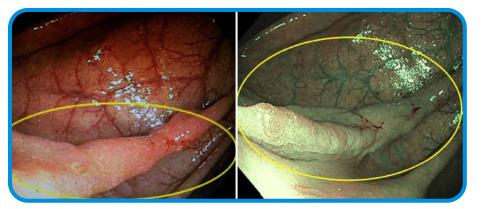

Fig. 1: Residual polyp tissue with and without NBI prior to resection

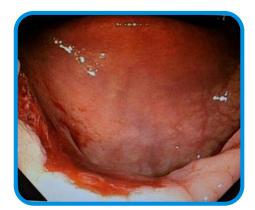

Fig. 2: Clean resection site with the CoinTip snare

### **Conclusion:**

The differentiated design features unique to the CoinTip snare allow for "more control of placement and ease of use, clean cut, and favorable safety profile."

-DR. PARTH J. PAREKH

©2020 STERIS Endoscopy or its affiliates. All Rights Reserved.

Unless otherwise indicated, all marks denoted with (a) or TM are registered with the U.S. Patent and Trademark office, or owned by STERIS or its affiliates

